

Cadaveric Dissection of Adult Neglected Talipes Equinovarus

K Sri Abhinav¹, M N S Aditya¹, Kishore Sesham¹, Yuvaraj Maria Francis², P K Sankaran¹

Learning Point of the Article:

Comprehensive anatomical knowledge and understanding of neglected clubfoot is crucial for precise surgical planning.

Abstract

Introduction: Congenital talipes equinovarus is a musculoskeletal deformity causing foot disability with plantar flexed, inverted and adducted foot. The deformities associated with club foot must be corrected at an early age to prevent long term residual disabilities.

Case Report: In this case, we describe a rare anatomical variation of the neglected adult club foot, which was noticed during routine dissection of lower limb for IMBBS in AIIMS, Mangalagiri. The adult neglected club foot was dissected to identify the exact soft tissue and bony abnormalities involved in the deformity. The plantar fascia, long flexor tendons of foot, ligaments of tarsal joints and thick fibrous aponeurotic sheaths were taut and causing the deformity was identified. The talar head was displaced medially subluxating the navicle and cuboid inferiorly misaligning the talocalcaneo navicular joint and calcaneocuboid joint. In addition, deep arches of foot were prominent with stout metatarsals in fixed hyperextended deformity.

Conclusion: The knowledge about the bony and soft-tissue abnormalities can be helpful for an orthopedician in the surgical correction of club foot in adults and can take precautions in preventing relapse as it requires soft-tissue releases, tendon lengthening procedures, and osteotomies in neglected club foot.

Keywords: Clubfoot, cadaveric dissection, neglected clubfoot, foot deformity.

Introduction

Clubfoot is a congenital deformity that is defined as the inward twisting of the foot, resulting in a plantar flexion, inversion, and adduction of the foot. Clubfoot is one of the most common congenital musculoskeletal deformities, with an incidence of approximately one in every 1000 live births globally [1,2]. Clubfoot can occur as an isolated defect, idiopathic, or secondary to another neuromuscular condition. The process in which clubfoot develops is still under investigation, but it is a multifactorial process under the influence of genetic and

environmental factors that drive the development of abnormal bone, muscle, tendon, and ligaments in the foot [3]. Genetic susceptibility appears to play a substantial role in clubfoot, as demonstrated by an increased incidence in families with a history of clubfoot [4]. Environmental factors during fetal development have also been reported, such as abnormal neuromuscular development, in utero positioning of the fetus, or vascular disturbance during development, which also appears to contribute to the malformation of clubfoot. An abnormality in the development of the muscles, tendons, and ligaments which

Author's Photo Gallery



Dr. K Sri Abhinav



Dr. M N S Aditya



Dr. Kishore Sesham



Dr. Yuvaraj Maria Francis



Dr. P K Sankaran

Access this article online

Website:
www.jocr.co.in

DOI:
<https://doi.org/10.13107/jocr.2026.v16.i07.7588>

¹Department of Anatomy, All India Institute of Medical Sciences, Guntur, Andhra Pradesh, India,
²Department of Anatomy, ESIC Medical College and Hospital, Chennai, Tamil Nadu, India.

Address of Correspondence:

Dr. P K Sankaran,
Department of Anatomy, All India Institute of Medical Sciences, Mangalagiri, Andhra Pradesh, India.
E-mail: drpks@live.com

Submitted: 20/04/2026; Review: 23/05/2026; Accepted: June 2026; Published: July 2026

DOI: <https://doi.org/10.13107/jocr.2026.v16.i07.7588>

© The Author(s). 2026 Open Access. This article is distributed under the terms of the Creative Commons Attribution 4.0 International License (<https://creativecommons.org/licenses/by-nc/4.0/>), which permits unrestricted use, distribution, and non-commercial reproduction in any medium, provided you give appropriate credit to the original author(s) and the source, provide a link to the Creative Commons license, and indicate if changes were made. The Creative Commons Public Domain Dedication waiver (<http://creativecommons.org/publicdomain/zero/1.0/>) applies to the data made available in this article, unless otherwise stated.

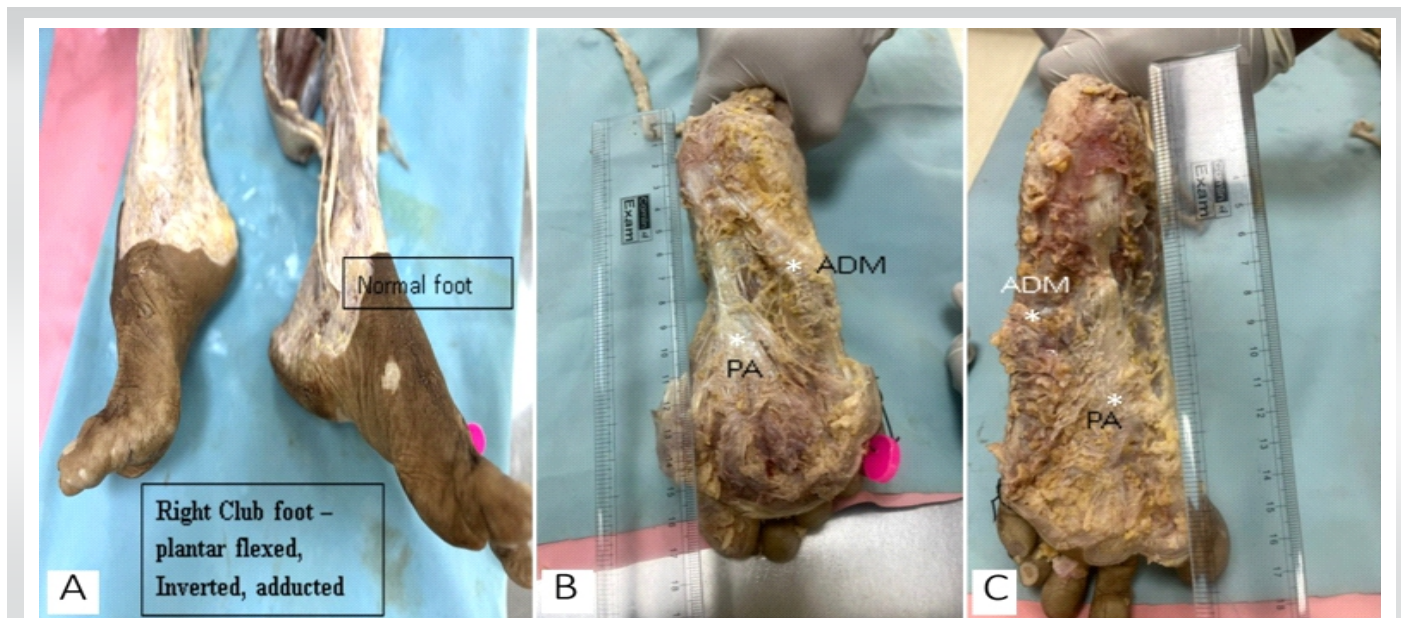

Figure 1: Anatomical abnormalities in a neglected adult talipes equinovarus foot. (a) Plantar-flexed, inverted, and adducted right foot with shortened limb length. (b and c) Shortened right foot length with a thick, taut plantar aponeurosis. The abductor digiti minimi exhibits a thick fibrous aponeurosis, while its muscle belly remains distinct.

stabilize the foot will contribute to establish the inward twisting position known as clubfoot [5]. Early treatments for infants with clubfoot deformities are critical to avoid long-term disability and enhance functional outcomes for children affected by clubfoot. The Ponseti non-surgical casting protocol is widely accepted to correct the foot position. In cases that do not respond adequately to conservative treatment or in recurrent deformities, surgical intervention may be required to release tight tendons and correct bone alignment [6]. With appropriate treatment, most individuals with clubfoot can achieve a normal range of motion and engage in typical physical activities, and without any treatment, it will lead to neglected clubfoot and further complications [7,8]. Reviewing the cadaveric details of abandoned clubfoot case can provide insight into anatomical structure or surgical considerations that may develop for individuals who present in adulthood. These anatomical changes can provide information to surgeons to improve surgical precision and outcomes in neglected or recurrent cases of clubfoot, which can improve individuals' overall function and quality life.

Cadaveric Dissection of Neglected Club Foot

During routine First MBBS dissection of lower limb (LL) in a 55 year old male cadaver, the right LL was short than left LL and the right foot was pointed downwards in plantar flexed position and the sole was facing inverted position Fig. 1a. It also showed atrophy in left upper limb muscles and also absence of pectoralis major with prominent pectoralis minor and the

thoracic cage was asymmetrical with right lungs completely collapsed with fibroses. The right calf was small, and the right tendocalcaneus was contracted in length, width, and taut with a smaller muscle belly than the left Fig. 2.

The muscle bellies of tibialis posterior (TP), flexor hallucis longus (FHL), and flexor digitorum longus was smaller than left. The flexor retinaculum was normally placed and attached with normal tendon arrangements. There was limited passive dorsiflexion with a thick extensor retinaculum holding the extensor tendons in heightened tension, further restricting the range of motion in the affected foot. In the sole of the foot, the plantar aponeurosis (PA) was a thick band of fibrous tissue with marked shortening and increased tension Fig 1b. This tightness may likely contribute to the high arch commonly associated with this foot anomaly. The affected foot has PA, which is 1 cm shorter than that of a normal foot. There was a distinctive thick fibrous band extending from lateral tubercle of calcaneum to the fifth metatarsal bone Fig. 1b superficial to abductor digiti minimi (ADM) and this band appears to be a thickened aponeurosis of ADM and may play a role in the abnormal deep cavus arch of the foot and positioning of the bones and joints in this anomaly, the left side the ADM is more of muscle belly and becomes tendon near the insertion Fig. 1c. Deep to that fibrous aponeurosis and lateral to calcaneum there was a blind bony cavity extending deep upto lateral malleolus and filled with fat Fig. 3a. There was also a fibrous arched sheath extending from the medial tubercle of calcaneum to the navicular bone, base of first metatarsal and to the abductor

Figure 2: Muscle girth and tendon measurements in a neglected adult talipes equinovarus limb. (a) Measurement of the muscle girth of the gastrocnemius, highlighting muscle atrophy in the affected limb. (b) Measurement of the soleus muscle girth with the gastrocnemius intact, demonstrating relative muscle bulk. (c) Measurement of the length of the tendocalcaneum, emphasizing its shortening and tautness. (d) Dissection of the deep flexor muscles of the leg, revealing structural abnormalities in the tibialis posterior, flexor hallucis longus, and flexor digitorum longus. (e) Extensor muscles of the leg, showing thickened and taut tendons contributing to restricted dorsiflexion in the affected foot.

hallucis muscle (Fig. 3b and d). The FHL tendon in the foot was extremely taut with a considerable gap filled with fat between skeleton of the foot and the tendon, with an appearance of a string of a bow Fig. 3c and d. This appearance was holding the foot in a characteristic inversion and adduction position of this anomaly. The peroneus longus (PL) muscle in the foot, after inserting into the cuboid laterally, the tendon continued to the base of the first metatarsal for insertion in an extremely taut position Fig 3d.

The long plantar ligaments, Figs. 3b and 4a, which provide support to the arch, were reduced in length compared to the left, and this may contribute to the rigidity and immobility of the foot. The right foot exhibited a deep cavus arch due to tight ligaments and muscle tendons. The right metatarsal heads, particularly the heads of the first and second metatarsals, were prominent in this specimen, appearing to be a major direct contact in weight bearing Fig. 4a and b. This prominence may result from alterations in the alignment and positioning of the metatarsal bones characteristic of this deformity. The navicle has subluxated inferiorly from the talus head, and the cuboid is displaced inferiorly from the calcaneum Fig. 4c and d resulting in inversion deformity.

Discussion

This study presents a comprehensive cadaveric dissection of an adult case of neglected talipes equinovarus (TEV), examining the anatomical abnormalities at multiple levels, including fascia, ligaments, muscles, tendons, bones, and joints. The findings highlight shortened PA, thickened fibrous bands, contracted tendons, and malpositioned tarsal bones, all contributing to the rigid deformity characteristic of TEV. These observations provide significant insights into the structural pathology of long-standing, untreated clubfoot, which is crucial for understanding its progression and for optimizing surgical interventions. The anatomical findings were listed in Table 1.

Bony and muscular defects

The anatomical defects involving bones and soft-tissues lead to malpositioned tarsal bones, muscles atrophy, and leg shortening with a characteristic position of the foot [9]. There are lots of studies done on these factors in stillborn and new born fetus to explain the patho-anatomical cause for the defect. There are alterations in the development of tarsal bones in terms of its shape, size with its articular relationship with each other in still birth fetus causing idiopathic congenital club foot [10].

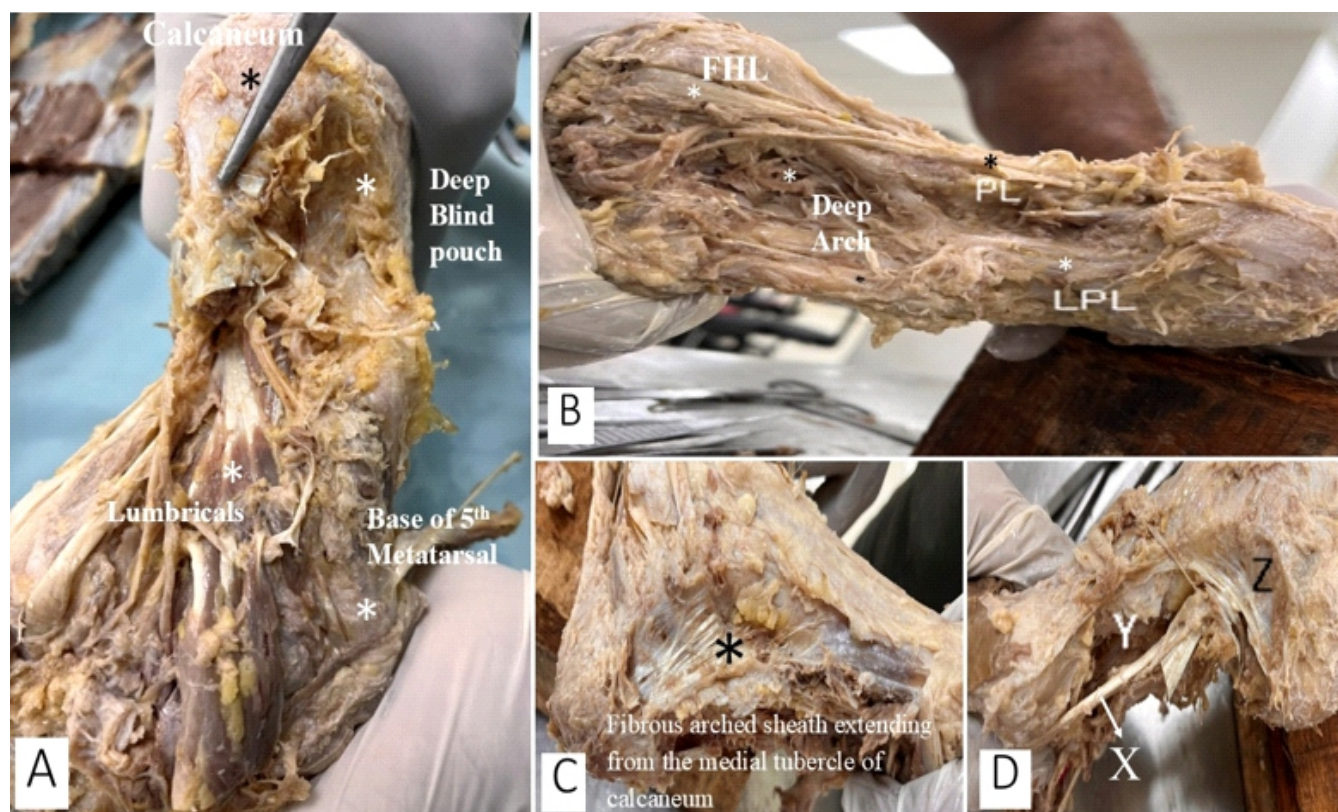

Figure 3: Anatomical structures in a neglected adult talipes equinovarus dissected foot. (a) A deep blind pouch filled with fat is located lateral to the calcaneum and posterior to the base of the fifth metatarsal bone, with blood vessels, nerves, and muscles crowded within the narrow arch of the foot. (b) A fibrous sheath extends from the medial tubercle of the calcaneum to the navicular bone, base of the first metatarsal, and continues with the abductor hallucis. (c) The flexor hallucis longus (FHL) tendon is taut, curving, and crossing the prominent base of the first metatarsal before inserting into the great toe. The peroneus longus enters the sole, inserting into the cuboid and extending as a thick tendon to the base of the first metatarsal, contributing to exaggerated arching by holding the foot's skeleton tight from lateral to medial. LPL-Long plantar ligament. (d) The sole of the foot exhibits a taut FHL tendon (X) resembling a bowstring, with considerable space filled with fat (Y) deep to it. The arched fibrous sheath extending from the medial tubercle of the calcaneum to the first metatarsus is also visible (Z).

This dissection of an adult cadaveric clubfoot (around 60 years old) revealed significant malpositioning of the talus, calcaneum, and navicular bones, affecting the talocalcaneal and talonavicular joint axes. The talus was plantarflexed, with its neck deviated medially, forcing the calcaneum into inversion and adduction. This abnormal bone positioning is well-documented in fetal and infant cadaveric studies, where similar findings have been reported as primary contributors to the structural rigidity of clubfoot [11]. During correcting the neglected club foot by everting, the calcaneum will compress the anterior aspect against the talus, and only by abducting the calcaneum, the deformity can be completely corrected [12]. In the forefoot, the metatarsal heads were so prominent since they are the weight-bearing points, and this has led to stout, thick metatarsals and exaggerating the arches of foot deeper.

In addition, shortened and atrophic muscle bellies of TP, FHL, and PL were observed, with their tendons appearing taut and fibrotic. Prior research has indicated that the severity of clubfoot is inversely proportional to muscle fiber length, as shorter fibers lead to increased collagen deposition and fibrosis,

reducing flexibility [13]. In agreement with these studies, our findings suggest that the chronic shortening of tendons fixes the foot in an adducted and inverted position, reinforcing the structural rigidity of neglected TEV. The severity of the club foot is inversely proportional to the length of the muscle fibers and tendons; as a result, any tendon lengthening procedure can replace muscle fiber with excess collagen, leading to relapse within a few years of surgery [14].

Joint and ligament defects

This dissection highlighted a misaligned talocalcaneonavicular joint, subluxation of the navicular bone inferiorly from the talar head, and inferior displacement of the cuboid from the calcaneum. These joint alterations, combined with taut long plantar ligaments, contributed to the fixed inversion and adduction deformity. Similarly, a study conducted on still birth fetuses showed findings with taut long, short plantar ligaments, tibionavicular (deltoid) ligament, and calcaneonavicular (spring) ligaments. Previous literature supports these findings,

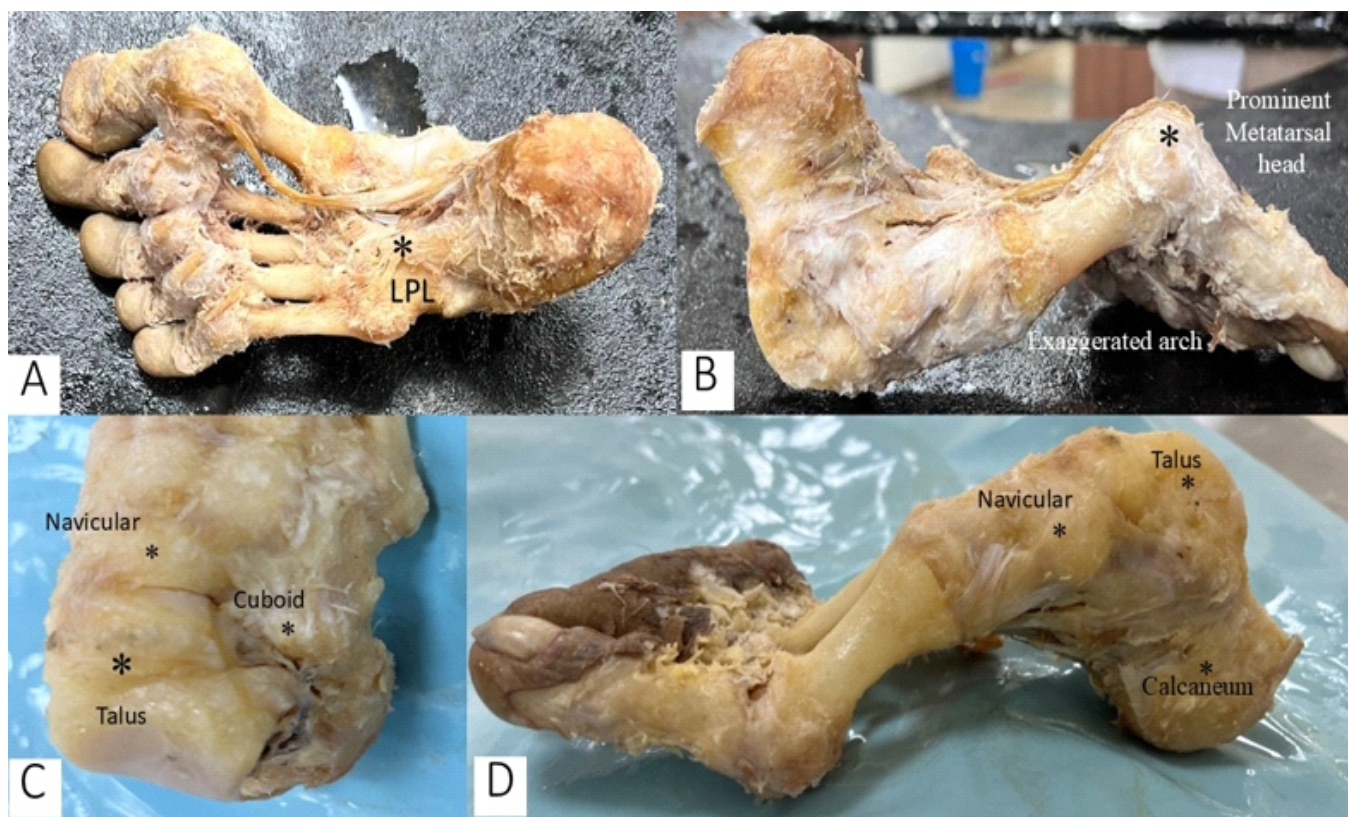

Figure 4: Skeletal abnormalities in a neglected adult talipes equinovarus foot. (a) Foot skeleton with all soft-tissues removed, revealing exaggerated medial, lateral, and transverse arches, along with a prominent first metatarsal head, which serves as the primary weight-bearing point. The long plantar ligaments, extending from the calcaneum to the base of the lateral metatarsals, appear shortened. (b) Foot skeleton in an upside-down orientation, highlighting the deep exaggerated arches and prominent metatarsal heads. (c and d) Subluxation of the talus medially from the navicular (N) bone and displacement of the cuboid from the calcaneum, contributing to the characteristic deformity of the foot.

showing that chronic misalignment of these joints leads to contractures of associated soft tissues, making correction through conservative means more difficult [15]. The thickened extensor retinaculum observed in this case further restricted dorsiflexion, exacerbating the equinus deformity. The importance of the extensor retinaculum in restricting dorsiflexion has been emphasized in previous studies, with surgical release of this structure recommended in cases of relapsed clubfoot [16]. This malorientation of the articular facets in the talocalcaneo-navicular joints in the neglected club foot cannot be corrected accurately using surgery, but can be minimized using serial manipulations and castings, normalizing the talar neck and navicular articular surfaces [17]. The fusion of joints like talonavicular, calcaneocuboid, and talus with the medial cuneiform was performed using internal fixations with lateral release of fibrous tissue and plantar ligaments in neglected club foot can result in a normal plantigrade foot [18].

Aponeurotic and fascial defects

The shortened and thickened PA played a major role in sustaining the deep cavus deformity, leading to prominent metatarsal heads as the primary weight-bearing points. A

distinctive fibrous band extending from the lateral tubercle of the calcaneum to the fifth metatarsal was observed, which may represent a thickened aponeurosis of the ADM, potentially worsening the exaggerated arch deformity. Such fibrous bands have not been previously reported in TEV literature, making this an important novel observation. In addition, a blind bony cavity lateral to the anterior calcaneum filled with fat was noted, possibly resulting from long-standing abnormal forces on the calcaneocuboid joint. This osseous abnormality has not been described in previous TEV studies and may represent a compensatory response to chronic mechanical stress. The maldevelopment of talocalcaneo-navicular joint and calcaneocuboid joint occurs due to ossification of misaligned bones exposed to abnormal external forces, leading to abnormal bony anatomy [19]. The foot shape cannot be restored when fully ossified in a neglected club foot, and it mostly requires osteotomy surgeries for correcting the defect [20].

Surgical implications

Our findings reinforce the need for extensive soft-tissue releases, tendon lengthening procedures, and, in severe cases, osteotomies for correction of neglected TEV. Prior studies have

Table 1: Structural abnormalities of foot tissues in club foot

S. No	Tissues	Abnormality
1	Fascia	PA is shortened and taut
		Medial and lateral thick fibrous bands from calcaneum metatarsals, which may play a role exaggerated arch
2	Ligaments	Contracted long plantar ligaments
		• Thickened extensor retinaculum
3	Muscles and tendons	Short contracted tendocalcaneus, ADM, FH, and PL muscle with high tension and atrophied.
		FHL tendon is with high tension, making bow string appearance.
4	Bones	Blind bony cavity filled with fat pouches in the lateral aspect of calcaneum
		Exaggerated arches of foot
		Prominent metatarsal heads
		Fixed hyperextended deformity in the metatarsophalangeal joint.
5	Joints	Talocalcaneonavicular joint is malpositioned

PA: Plantar aponeurosis, FHL: Flexor hallucis longus, ADM: Abductor digiti minimi, FH: Flexor hallucis, PL: Peroneus longus

shown that Ponseti casting is effective for early clubfoot management, but in neglected adult cases, surgical intervention becomes necessary [21]. The shortened and taut tendons identified in this study highlight the need for Achilles tenotomy, TP lengthening, and lateral column lengthening procedures in the surgical management of severe TEV cases. The role of medial and lateral fibrous aponeurotic bands in maintaining the cavus deformity suggests that plantar fasciotomy and release of these bands should be considered in surgical correction. In addition, the deep-seated osseous abnormalities identified emphasize the potential need for wedge resections of tarsal bones in rigid, neglected cases, a technique supported by recent surgical literature [22]. In neglected adult club foot correction requires extensive soft-tissue releases with wedge resection of bones involved and fusion of certain tarsal joints so that the affected foot should be normal appearing with plantigrade movements. However, the residual deformities like forefoot adducted, valgus ankle, and <10% of heel varus/valgus are acceptable, the knowledge of the abnormal soft tissue and bony factors should be corrected appropriately to prevent relapse [23].

Genetic and developmental considerations

Recent genetic research has identified mutations in PITX1, HOXD, HOXC9, A9, and TP63 genes as contributors to TEV [24]. These genes regulate LL formation, tendon development, and muscle differentiation, explaining the muscular atrophy and abnormal skeletal positioning observed in this case. In

addition, altered DNA methylation patterns and chromosomal variations at 17q23 have been linked to increased clubfoot susceptibility [25]. Furthermore, epigenetic changes in the patterns of DNA methylation can later contribute to clubfoot [26]. A combination of genetic and environmental factors may contribute to TEV pathogenesis.

Strengths of the study

- Detailed cadaveric analysis of a neglected, adult TEV case provides insights into the long-term effects of untreated clubfoot
- Identification of novel fibrous bands and deep osseous cavities, which have not been previously documented in TEV literature
- Correlation of anatomical findings with genetic studies, offering a developmental perspective on TEV pathology
- Inclusion of high-resolution images demonstrating key anatomical abnormalities, enhancing the clinical applicability of the findings.

Limitations of the study

- Single cadaveric specimen limits generality; additional cases are needed to confirm findings
- Lack of histological analysis of fibrous tissue, which could further elucidate the composition and pathology of the observed contractures
- Inability to assess the functional biomechanics of the affected limb due to postmortem nature of the study
- Limited discussion of neurovascular components, which may also play a role in TEV progression.

Conclusion

This cadaveric dissection of a neglected adult TEV foot provides critical insights into the structural abnormalities contributing to rigidity due to deformity. The shortened tendons, misaligned joints, and fibrotic soft tissues collectively contribute to the classic TEV presentation. The newly identified fibrous bands and bony cavities highlight previously unreported anatomical changes, emphasizing their potential role in TEV pathogenesis. Surgical correction must address all components, such as muscles, tendons, fascia, and bone, to prevent recurrence. Future research should incorporate histological studies, multi-specimen dissections, and biomechanical analyses to further refine our understanding of TEV pathology.



Clinical Message

Clubfoot, a prevalent congenital deformity, can lead to lifelong disability and social stigma if left untreated. Timely diagnosis, thorough examination, and informed intervention, grounded in anatomical knowledge, are crucial for effective treatment planning and optimal functional recovery. Orthopedic surgeons play a vital role in enhancing mobility and quality of life through surgical interventions. By raising awareness and ensuring access to early treatment, we can prevent permanent disability, alleviate healthcare burdens, and promote inclusivity. Early action can significantly improve outcomes, empowering individuals with clubfoot to lead active, fulfilling lives.

Declaration of patient consent: The authors certify that they have obtained all appropriate patient consent forms. In the form, the patient has given the consent for his/ her images and other clinical information to be reported in the journal. The patient understands that his/ her names and initials will not be published and due efforts will be made to conceal their identity, but anonymity cannot be guaranteed.

Conflict of interest: Nil **Source of support:** None

References

1. Ponseti IV. Treatment of congenital club foot. *J Bone Joint Surg Am* 1992;74:448-54.
2. Dobbs MB, Gurnett CA. Update on clubfoot: Etiology and treatment. *Clin Orthop Relat Res* 2009;467:1146-53.
3. Ippolito E, Ponseti IV. Congenital club foot in the human fetus. A histological study. *J Bone Joint Surg Am* 1980;62:8-22.
4. Wynne-Davies R. Family studies and the cause of congenital club foot. *J Med Genet* 1965;2:227-32.
5. Kite JH. Principles involved in the treatment of congenital club-foot. 1939. *J Bone Joint Surg Am* 2003;85:1847.
6. Herzenberg JE, Radler C, Bor N. Ponseti versus traditional methods of casting for idiopathic clubfoot. *J Pediatr Orthop* 2002;22:517-21.
7. Zions LE, Dietz FR. Bracing following correction of idiopathic clubfoot using the Ponseti method. *J Am Acad Orthop Surg* 2010;18:486-93.
8. Ippolito E, Gorgolini G. Clubfoot pathology in fetus and pathogenesis. A new pathogenetic theory based on pathology, imaging findings and biomechanics-a narrative review. *Ann Transl Med* 2021;9:1095.
9. Windisch G, Anderhuber F, Haldi-Brändle V, Exner GU. Anatomical study for an updated comprehension of clubfoot. Part II: Ligaments, tendons and muscles. *J Child Orthop* 2007;1:79-85.
10. Barrie A, Varacallo M. Clubfoot. Treasure Island, FL: StatPearls Publishing; 2023.
11. Do Amaral E, Peixoto JB, Miyahara LK, Akuri MC, Moriwaki TL, Sato VN, et al. Clubfoot: Congenital talipes equinovarus. *Radiographics* 2024;44:e230178.
12. Ponseti IV, Smoley EN. The classic: Congenital club foot: The results of treatment. *Clin Orthop Relat Res* 2009;467:1133-45.
13. Dim EM, Edagha IA, Peter AI, Umoh IU, Ituen AM, Dim CO, et al. Congenital talipes equinovarus: A review. *J Orthop Surg Tech* 2002;5:474-86.
14. Kadhum M, Lee MH, Czernuszka J, Lavy C. An analysis of the mechanical properties of the ponseti method in clubfoot treatment. *Appl Bionics Biomech* 2019;2019:4308462.
15. Riemen A, Lim J, Wong K, Campbell D, Pease FJ, Barker SL. Current understandings in congenital talipes equinovarus. *Orthop Trauma* 2022;36:295-303.
16. Mustari MN, Faruk M, Bausat A, Fikry A. Congenital talipes equinovarus: A literature review. *Ann Med Surg (Lond)* 2022;81:104394.
17. Howard CB, Benson MK. Clubfoot: Its pathological anatomy. *J Pediatr Orthop* 1993;13:654-9.
18. Sobel E, Giorgini R, Velez Z. Surgical correction of adult neglected clubfoot: Three case histories. *J Foot Ankle Surg* 1996;35:27-38.
19. Windisch G, Anderhuber F, Haldi-Brändle V, Exner GU. Anatomical study for an update comprehension of clubfoot. Part I: Bones and joints. *J Child Orthop* 2007;1:69-77.
20. Eidelman M, Kotlarsky P, Herzenberg JE. Treatment of relapsed, residual and neglected clubfoot: Adjunctive surgery. *J Child Orthop* 2019;13:293-303.
21. Palmanovich E, Ip W, Em H, Spanko J, Nyska M, Lehnert B, et al. Promising results in a 3-year follow-up for adults undergoing a one-stage surgery for residual talipes equinovarus as part of a humanitarian mission in Vietnam. *J Orthop Surg Res* 2022;17:493.
22. Butt MN, Perveen W, Ciongradi CI, Alexe DI, Marryam M, Khalid L, et al. Outcomes of the ponseti technique in different types of clubfoot-a single center retrospective analysis. *Children (Basel)* 2023;10:1340.
23. Nordin S, Aidura M, Razak S, Faisham W. Controversies in congenital clubfoot: Literature review. *Malays J Med Sci*

2002;9:34-40.

24. Naseem Khan Y, Mahmud MI. Exploring the genetic and pathobiological pathways of talipes equinovarus: A short narrative review. *Ital J Anat Embryol* 2024;128:25-33.

25. Xie X, Huang B, Su L, Cai M, Chen Y, Wu X, et al. Prenatal diagnosis and genetic etiology analysis of talipes equinovarus by chromosomal microarray analysis. *BMC Med Genomics* 2023;16:298.

26. Yong BC, Xun FX, Zhao LJ, Deng HW, Xu HW. A systematic review of association studies of common variants associated with idiopathic congenital talipes equinovarus (ICTEV) in humans in the past 30 years. *Springerplus* 2016;5:896.

Conflict of Interest: Nil

Source of Support: Nil

Consent: The authors confirm that informed consent was obtained from the patient for publication of this article

How to Cite this Article

Abhinav KS, Aditya MN, Sesham K, Francis YM, Sankaran PK. Cadaveric Dissection of Adult Neglected Talipes Equinovarus *Journal of Orthopaedic Case Reports* 2026 July;16(07):65-72.