Fish Mouth Closure of Horizontal Cleavage Tear of the Meniscus using Self-locking Modified Racking Hitch Knot (HitPat knot). - A Technical Note

Hitendra G Patil¹, Milind V Pimprikar¹, Chinar K Patil²

Learning Point of the Article:

Time-saving and cost-effective solution for closure of horizontal cleavage tears of the meniscus.

Introduction: Horizontal cleavage tears (HCT) of the meniscus are treated with fish-mouth closure with sutures using different methods. Using a no. 0 fiber wire and taking bites through both the flaps using a suture passing device and tying multiple knots is a cost-effective technique. A racking hitch knot is an option for all inside repairs of HCT. It needs multiple half hitches for locking the knot.

Surgical Technique: We used a modification of the racking hitch knot (HP knot), making it a self-locking knot, so it does not need half hitches. Loop of no. 0 fiber wire is passed across both the flaps of the meniscus and a modified racking hitch knot tied in one goes closing the fish mouth.

Conclusion: This modification (HP knot) saves operative time, it is cost-effective and has the distinct advantage of a reduction in the size of the final knot construct.

Keywords: Horizontal cleavage tears, fish mouth closure, racking hitch knot.

Introduction

Horizontal cleavage meniscus tears are a common orthopedic injury [1]. Horizontal cleavage tears (HCT) of the meniscus are treated with debridement of the flaps, rasping the edges, and closure of the flaps with sutures to achieve stable repair. Various methods are used to accomplish the repair, including an allinside device [2, 3] or using a suture passing device [4, 5] and taking a bite through both flaps of the meniscus, using a sliding knot and half hitches. We used a modification of the racking hitch knot for repair of horizontal cleavage tear of the meniscus.

Surgical Technique

The patient is supine under spinal anesthesia with lateral thigh support applied at the level of the tourniquet. Standard arthroscopy portals are created for meniscus repair. Pie crusting of the medial collateral ligament is done to prevent the scuffing of the cartilage. The portals are switched to get a proper trajectory for the passage of the suture passing device.

After debridement of the horizontal cleavage tear (Fig. 1a), a single bite is taken through both the flaps with a no. 0 fiber wire using the antegrade suture passing device (Fig. 1b). The fiber wire loop is then delivered through the working portal (Fig. 1c). Then, the surgeon places the thumb and index finger down to up through the loop, and the same strands of thread are held to make a double loop (Fig. 2a, b, and c). The loop should look similar to

Access this article online Website: www.jocr.co.in DOI: https://doi.org/10.13107/jocr.2024.v14.i04.4408





Author's Photo Gallery



Dr Pimprikar's ADTOOS Clinics, Nashik, Maharashtra, India Qiagen Digital Insights, USA

Address of Correspondence:

Pimprikar Hospital, Chowk no 5, Govind Nagar, Nashik - 422 009, Maharashtra, India

E-mail: drhitendrapatil@gmail.com

Submitted: 27/01/2024; Review: 13/02/2024; Accepted: March 2024; Published: April 2024

DOI: https://doi.org/10.13107/jocr.2024.v14.i04.4408

This is an open access journal, and articles are distributed under the terms of the Creative Commons Attribution-NonCommercial-ShareAlike 4.0 License https://creativecommons.org/licenses/by-ncsa/4.0/, which allows others to remix, tweak, and build upon the work non-commercially, as long as appropriate credit is given and the new creations are licensed under the identical terms



PatilHG,etal www.jocr.co.in

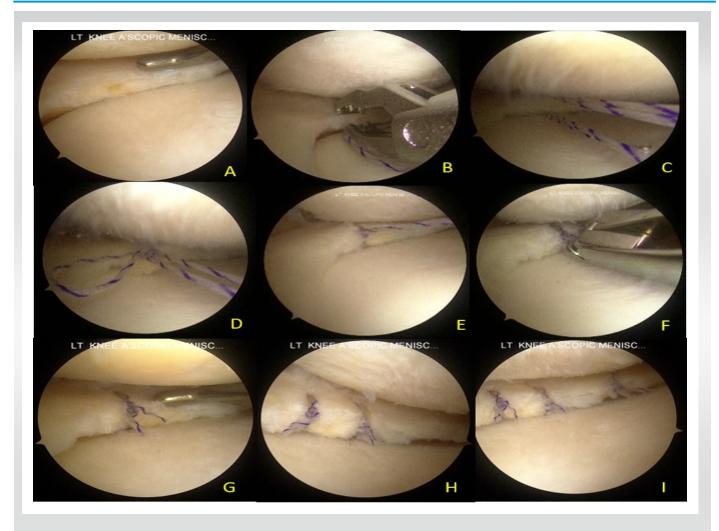

Figure 1: Intraoperative view. (a) Meniscus tear rasped. (b) Bites are taken through both the flaps with a no. 0 fiber wire using the antegrade suture passing device. (c) The fiber wire loop is then delivered through the working portal. (d) By pulling the two ends of the threads knot is brought into the joint. (e) By "To and Fro" motion knot gets locked and it closes meniscus flap. (f) Remaining sutures are cut. (g) Stability is confirmed. (h) Second bite. (I) Third bite.

what is shown in Fig. 2d.

Both suture tails are passed through the double loop in opposite directions to each other (Fig. 2e, f, and g). The two ends of the suture are pulled, drawing a knot into the joint (Fig. 1d and Fig. 2h). This maneuver closes the meniscus flaps on each other (Fig. 1e and Fig. 2i).

The knot is self-locking and gets tightly secured by making the suture tails rock in a "To and Fro" fashion. With the help of a suture cutter, the remaining threads are cut (Fig. 1f and Fig. 2j). This procedure is repeated multiple times as per the extent of tear (Fig. 1h and i).

Discussion

Clinical reports on horizontal cleavage tear repair had shown

good results [6, 7]. Kurzweil et al. in their systematic review reported a 78% healing rate [7]. Options available for fish mouth closure of horizontal cleavage tear of medial meniscus are either take one superior and one inferior capsular bite by inside out or all inside device such as fast fix or pass fiber wire through both the flap of the meniscus using suture passing device and tie the knot manually. Though it is time-saving, there is always a cost concern for using all inside devices. The insideout technique needs the use of a safety incision, which adds to the operative time [8]. Passing fiber wire through the meniscus flap and manually tying the knot is cost-effective, but it needs multiple knots to secure it. Hence, it adds time to operative procedures, especially in tight joints. Furthermore, the final knot could be bulkier.

Sanada et al. [9] used a raking hitch knot [10, 11] for all-inside



PatilHG, et al www.jocr.co.in

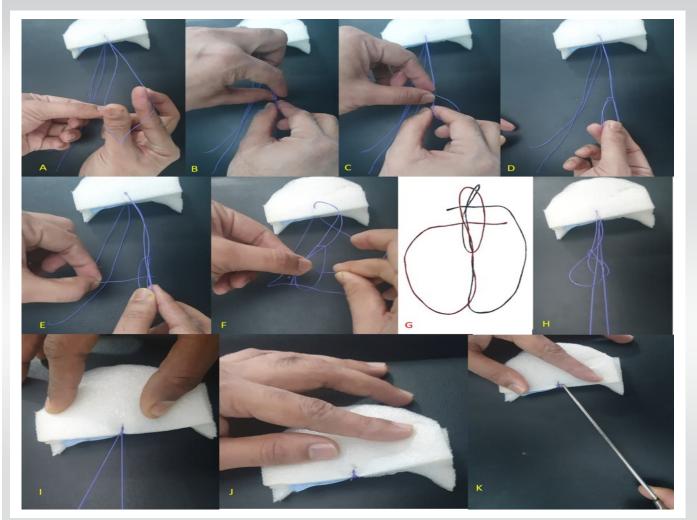

Figure 2: Demonstration on meniscus model. (a) Place the thumb and index finger down to up through the loop. (b) Same strands of threads held. © It creates a double loop. (d) Lateral view of the double loop. Lateral view of the double loop. (e) One of one suture tail is passed through the loop in right to left direction. Onay of one suture tail is passed through the loop in right to left direction. (f) Remaining suture tail is passed through the loop in opposite direction. (g) Should look like this. (h) The two ends of the suture are pulled, drawing a knot into the joint. The two ends of the suture are pulled, drawing a knot into the joint. (i) By "To and Fro" motion knot gets locked and it closes meniscus flap. (j) Remaining sutures are cut. (k) Stability is confirmed with the probe.

repair for a radial tear at the posterior horn of the lateral meniscus. They recommended multiple half hitches to secure the knot, which adds to the time of the procedure.

We tried modifying the racking hitch knot to take advantage of all the methods, i.e., cost-effectiveness and saving operative time. Our modified racking hitch knot (HP knot) is self-locking. The knot is complete in one step, it does not need a cannula as only a single bite is taken, saving operative time, especially in tight joints. We have confirmed the stability of the knot on the model as well as intraoperatively by pulling the knot with the probe. Furthermore, the knot is relatively less bulky, so concern about rubbing it against the femoral condyle is minimized. It is cost-effective as well.

Conclusion

Our modification of the racking hitch knot (HP knot) for fish mouth closure of horizontal cleavage tear of the meniscus is cost-effective and time-saving. The final knot is less bulky.

Clinical Message

Modified racking hitch knot is a time-saving and cost-effective solution for closure of horizontal cleavage tear of the meniscus.

PatilHG,etal www.jocr.co.in

Declaration of patient consent: The authors certify that they have obtained all appropriate patient consent forms. In the form, the patient has given the consent for his/ her images and other clinical information to be reported in the journal. The patient understands that his/ her names and initials will not be published and due efforts will be made to conceal their identity, but anonymity cannot be guaranteed.

Conflict of interest: Nil Source of support: None

References

- 1. Metcalf MH, Barrett GR. Prospective evaluation of 1485 meniscal tear patterns in patients with stable knees. Am J Sports Med 2004;32:675-80.
- 2. Tiftikçi U, Serbest S. Repair of isolated horizontal meniscal tears with all-inside suture materials using the overlock method: outcome study with a minimum 2-year follow-up. J Orthop Surg Res 2016;11:131.
- 3. Woodmass JM, Johnson JD, Wu IT, Saris DB, Stuart MJ, Krych AJ. Horizontal cleavage meniscus tear treated with allinside circumferential compression stitches. Arthrosc Tech 2017;6:e1329-33.
- 4. Brooks KR. Vertical lasso and horizontal lasso sutures for repair of horizontal cleavage and horizontal oblique meniscal tears: Surgical technique and indications. Arthrosc Tech 2017;6:e1767-73.
- 5. Accadbled F, Cassard X, Sales de Gauzy J, Cahuzac JP. Meniscal tears in children and adolescents: Results of operative treatment. J Pediatr Orthop B 2007;16:56-60.
- 6. Rubman MH, Noyes FR, Barber-Westin SD. Arthroscopic repair of meniscal tears that extend into the avascular zone. A

- review of 198 single and complex tears. Am J Sports Med 1998;26:87-95.
- 7. Kurzweil PR, Lynch NM, Coleman S, Kearney B. Repair of horizontal meniscus tears: A systematic review. Arthroscopy 2014;30:1513-1.
- 8. Magnussen RA, Mather RC, Taylor DC. Arthroscopy-assisted inside-out and outside-in meniscus repair. In: Scooty IN, editor. Insall & Scott Surgery of the Knee. 5thed. Philadelphia, PA: Churchill Livingstone; 2012. p. 275-82.
- 9. Sanada T, Iwaso H, Honda E, Yoshitomi H, Inagawa M. Allinside repair for radial tear at the posterior horn of the lateral meniscus: A figure-8 suture technique. Arthrosc Tech 2021;10:e1973-7.
- 10. Eyberg BA, Walker JB, Harmsen SM, Gobezie R, Denard RJ, Lederman ES. Suture cerclage for stabilizing the humeral shaft during shoulder arthroplasty. JSES Int 2020;4:688-93.
- 11. Marissen R, Nelis M, Janssens M, Meeks M, Maessen J. A comparison between the mechanical behaviour of steel wires and ultra high molecular weight poly ethylene cables for sternum closure. Mater Sci Appl 2011;2:1367-74.

Conflict of Interest: Nil Source of Support: Nil

Consent: The authors confirm that informed consent was obtained from the patient for publication of this case report

How to Cite this Article

Patil HG, Pimprikar MV, Patil CK. Fish Mouth Closure of Horizontal Cleavage Tear of the Meniscus using Self-locking Modified Racking Hitch Knot (HitPat knot). A Technical Note. Journal of Orthopaedic Case Reports 2024 April; 14(4): 194-197.

