

Opportunistic Biological Augmentation during Acute Achilles Tendon Repair: A Novel Surgical Concept With Three-Year Follow-Up—A Case Report

Ahmed Alsaedawy A. Albeshlawy¹

Learning Point of the Article:

In acute Achilles tendon repair with poor-quality tissue, surgeons should preserve viable displaced local tissue for biological onlay augmentation without donor-site morbidity.

Abstract

Introduction: Acute Achilles tendon rupture may present intraoperatively with severely frayed and macerated tendon ends (“mop-end”), which can compromise primary repair strength and increase the risk of gap formation.

Case Report: A 43-year-old male sustained a right Achilles tendon rupture during recreational football. Ultrasound confirmed a complete rupture. Open surgical repair was performed 6 days after injury. Intraoperatively, both tendon ends were severely frayed with a classic “mop-end” appearance. Repair was performed using the Krackow locking-loop technique with non-absorbable polypropylene sutures, reinforced with a circumferential running polypropylene suture. A viable interposed local soft tissue, consistent with traumatically avulsed tissue arising from the distal gastrosoleus musculotendinous complex, was identified. Rather than discarding this tissue, the tissue was preserved and sutured directly over the repaired tendon, where it served as a biological onlay augmentation layer – a strategy we term “opportunistic biological augmentation,” defined here as the preservation and utilization of viable local soft-tissue encountered intraoperatively that would conventionally be discarded.

Results: At 3-year follow-up, the patient achieved full return to competitive football with no pain or functional limitation. The Achilles Tendon Total Rupture Score was 100/100.

Conclusion: Krackow repair with circumferential suture reinforcement combined with preservation of viable local soft tissue may provide additional biological support for healing in selected cases with poor tendon tissue quality, while avoiding donor-site morbidity and additional tissue harvest.

Keywords: Achilles tendon rupture, Krackow repair, mop-end, suture augmentation, opportunistic biological augmentation, intraoperative decision-making, poor tissue quality, tendon healing, return to sport.

Introduction

Acute Achilles tendon rupture is one of the most common sports-related tendon injuries, with an increasing incidence over recent decades, particularly among middle-aged men participating in recreational sports such as football [1]. Surgical

repair is widely favored in active individuals due to lower re-rupture rates compared with non-operative management, while achieving comparable functional outcomes in most studies [2, 3].

The Krackow locking-loop technique is commonly used for

Access this article online

Website:
www.jocr.co.in

DOI:
<https://doi.org/10.13107/jocr.2026.v16.i09.8096>

Author's Photo Gallery



Dr. Ahmed Alsaedawy A. Albeshlawy

¹Department of Orthopaedic Surgery, Khafji General Hospital, Khafji, Saudi Arabia.

Address of Correspondence:

Dr. Ahmed Alsaedawy A. Albeshlawy,
Department of Orthopaedic Surgery, Khafji General Hospital, Khafji, Saudi Arabia.
E-mail: dr_ortho19@outlook.com

Submitted: 17/06/2026; Review: 09/07/2026; Accepted: August 2026; Published: September 2026

DOI: <https://doi.org/10.13107/jocr.2026.v16.i09.8096>

© The Author(s). 2026 Open Access. This article is distributed under the terms of the Creative Commons Attribution 4.0 International License (<https://creativecommons.org/licenses/by-nc/4.0/>), which permits unrestricted use, distribution, and non-commercial reproduction in any medium, provided you give appropriate credit to the original author(s) and the source, provide a link to the Creative Commons license, and indicate if changes were made. The Creative Commons Public Domain Dedication waiver (<http://creativecommons.org/publicdomain/zero/1.0/>) applies to the data made available in this article, unless otherwise stated.



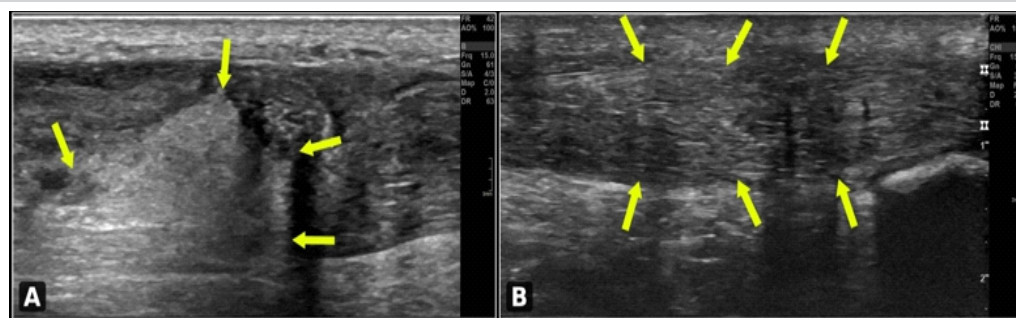

Figure 1: Ultrasound images of the right Achilles tendon: (a) pre-operative image demonstrating complete tendon rupture with loss of continuity and hypoechoic gap (yellow arrows indicate the rupture margins); (b) 3-year follow-up demonstrating restored tendon continuity with no evidence of re-rupture (yellow arrows delineate the intact repaired tendon).

primary repair due to its strong tendon purchase and biomechanical reliability. However, in cases where tendon ends are severely frayed or macerated, suture holding capacity may be compromised, increasing the risk of gap formation. Augmentation strategies, including suture reinforcement and autologous tissue augmentation, have been described to improve mechanical strength and reduce failure risk [4, 5]. The use of plantaris tendon augmentation combined with the Krackow technique has been demonstrated in acute repairs [4], and more recent evidence continues to support the role of local autologous tissue augmentation in selected cases [6].

Despite this, to date, little attention has been given to the preservation of viable traumatically displaced local soft-tissue encountered during acute Achilles tendon repair. These tissues are often discarded without consideration of their biological potential. This report describes a case of acute Achilles tendon rupture with severely compromised “mop-end” tissue treated with Krackow repair, circumferential suture reinforcement, and preservation of viable local soft-tissue sutured over the repaired tendon as a biological onlay augmentation layer, with favorable 3-year outcome.

Case Report

Clinical presentation

A 43-year-old male presented 2 days after sustaining a right Achilles tendon injury during recreational football. He reported sudden posterior ankle pain with inability to plantarflex or push off. He had no significant past medical history.

Clinical findings

- Positive Thompson test [7]
- Palpable gap over the Achilles tendon
- Loss of active plantarflexion strength.

Imaging

Ultrasound confirmed a complete Achilles tendon rupture with loss of continuity and a hypoechoic defect at the rupture site. At 3-year follow-up, ultrasound demonstrated restored tendon continuity with no evidence of re-rupture (Fig. 1a and b).

Operative findings and technique

Open repair was performed 6 days post-injury under general anesthesia with the patient in the prone position. A posterior longitudinal incision (~11 cm) was used with careful protection of the sural nerve.

Intraoperative findings

The rupture margins demonstrated (Fig. 2a, b, c, d):

- Severely frayed and macerated tendon ends
- Poorly defined margins consistent with “mop-end” appearance
- High-risk tissue quality for standard repair.

Primary repair

The Krackow locking-loop technique was performed using non-absorbable polypropylene sutures. Tendon approximation was achieved with appropriate tension balanced against the contralateral side. A circumferential running polypropylene suture was added to reinforce the repair construct and reduce gap formation (Fig. 2e and f).

Biological augmentation

A substantial viable local soft tissue was identified interposed between the repaired tendon and the posterior tibial surface. Its macroscopic appearance – including mixed pink-red coloration with white fibrous streaking, punctate bleeding on gentle manipulation, supple musculotendinous consistency, and anatomical location – was presumed to represent traumatically avulsed tissue arising from the distal gastrosoleus musculotendinous complex (yellow arrows, Fig. 2c and d). Histological confirmation was not obtained, as biopsy was not clinically indicated; the intraoperative decision was based on macroscopic assessment of viability, and histological analysis would not have altered the surgical plan regardless of the tissue type identified. Rather than discarding it, the tissue was preserved and sutured directly over the repaired tendon, where

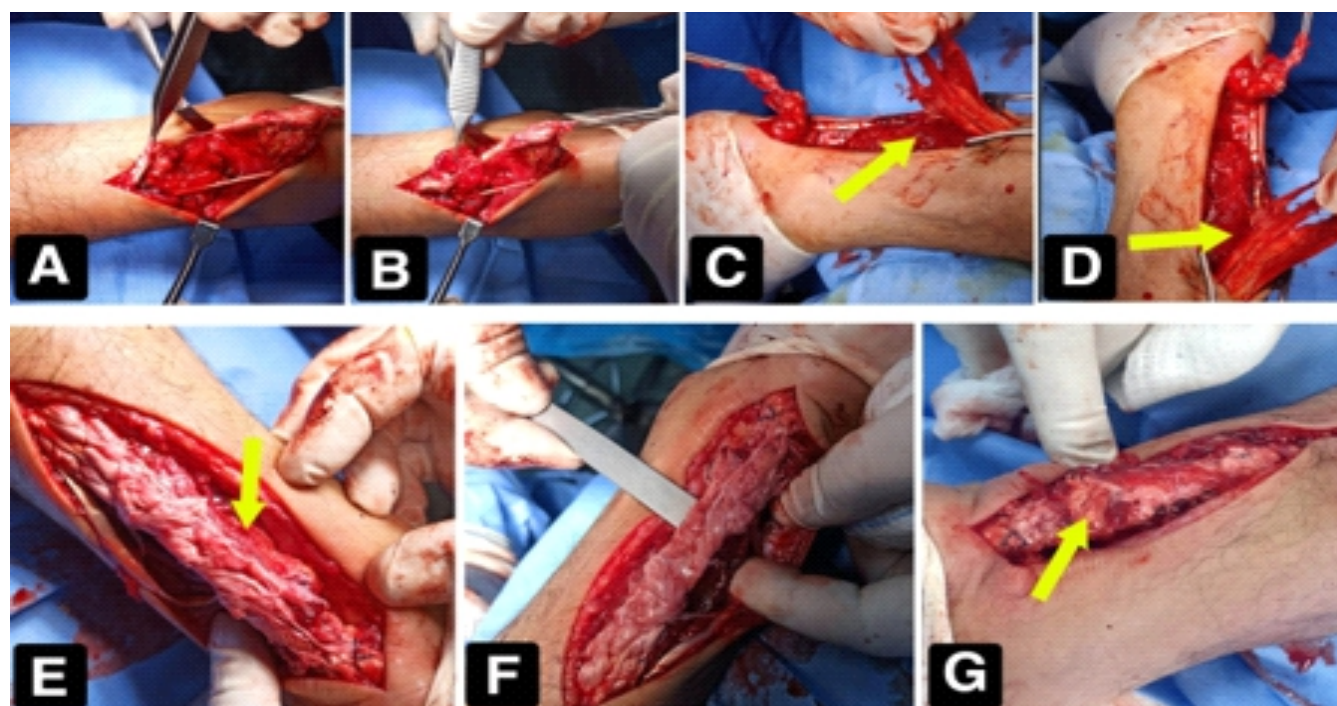

Figure 2: Intraoperative sequence: (a and b) complete rupture with severely frayed “mop-end” tendon ends; (c and d) macerated and poorly defined rupture margins; (e and f) Krackow locking-loop repair with circumferential polypropylene suture reinforcement and overlying preserved viable local soft-tissue sutured over the repaired tendon as a biological onlay augmentation layer; (g) layered wound closure. Yellow arrows indicate the viable local soft tissue (biological onlay augmentation layer): (c and d) the tissue identified in situ between the repaired tendon and the posterior tibial surface before mobilization; (e and g) the repair site following biological augmentation with the preserved viable local soft tissue.

it served as a biological onlay augmentation layer (yellow arrows, Fig. 2e and g). The wound was closed in layers (Fig. 2g) and the ankle immobilized in plantar flexion using a below-knee cast.

Post-operative management

Post-operative management followed a conservative, staged protocol as documented in the medical record:

- Weeks 0–5: Below-knee cast in plantar flexion
- Weeks 5–7: Posterior slab in neutral (plantigrade) position
- Week 7: Removal of immobilization – wound healed and tendon strength clinically accepted; the patient was encouraged to begin gentle self-directed ankle mobilization
- Week 8 (~2 months): Formal supervised physiotherapy initiated; partial weight-bearing (PWB) commenced; range-of-motion (ROM) exercises continued
- Week 11: PWB with single crutch; ROM exercises continued
- Week 13 (~3 months): Full weight-bearing (FWB) achieved; occasional ankle swelling noted, managed with limb elevation and continuation of ROM exercises.

Following the 13-week clinic visit, the patient did not attend further scheduled appointments. All subsequent rehabilitation milestones were reported by the patient at the 3-year follow-up assessment and are based on patient recall.

Table 1: Return-to-sport timeline following open Achilles tendon repair

Activity	Time postoperatively
Below-knee cast in plantar flexion	0–5 weeks
Posterior slab in neutral (plantigrade) position	5–7 weeks
Removal of immobilization; wound healed; initiation of gentle self-directed ankle mobilization	7 weeks
Supervised physiotherapy initiated; partial weight-bearing (PWB) commenced	8 weeks (~2 months)
PWB with single crutch + range-of-motion exercises	11 weeks
Full weight-bearing; occasional ankle swelling noted	13 weeks (~3 months)
Initiation of jogging (sand surface)*	5 months
Return to team training*	9 months
First competitive match*	12 months
Full return to pre-injury level*	16 months

***Milestones marked with an asterisk are based on patient recall at the 3-year follow-up visit (subject to recall bias), as scheduled clinic follow-up was discontinued after 13 weeks**



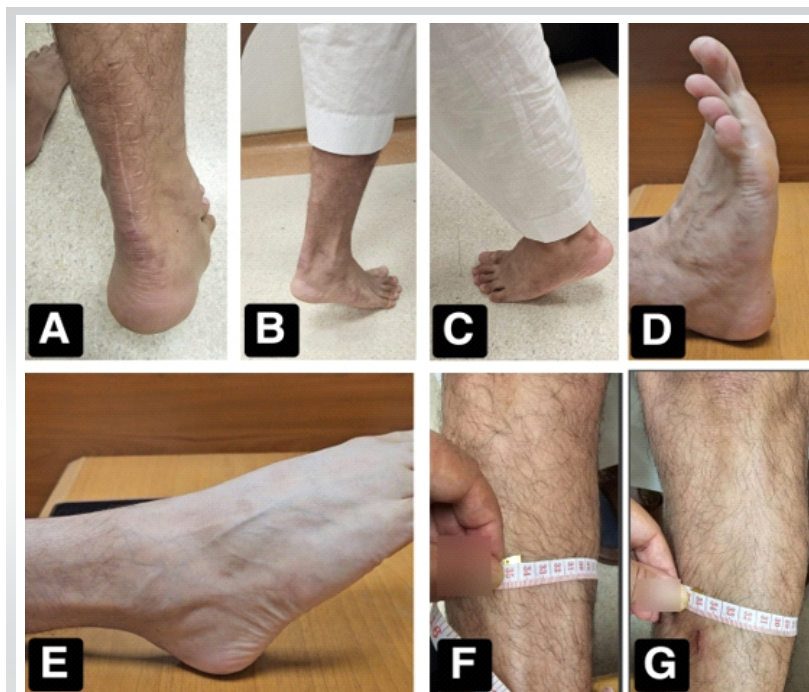

Figure 3: Clinical outcomes at 3-year follow-up: (a) well-healed surgical scar; (b and c) single-leg heel-rise on the operated and contralateral limbs; (d and e) full active ankle dorsiflexion and plantar flexion; (f and g) bilateral calf circumference measurements confirming no clinically significant asymmetry.

Return-to-sport timeline (Table 1)

Outcome at 3 years

At final follow-up, the patient demonstrated (Fig. 3):

- Full return to competitive football
- No pain or functional limitation
- Full symmetric ankle range of motion
- Successful single-leg heel-rise
- No significant calf atrophy
- Negative Thompson test.

Although numerical goniometric values were not formally recorded, clinical examination and supplementary photographic documentation (Fig. 3d and e) confirmed symmetrical full ankle motion comparable to the contralateral side. Video documentation of the post-operative full range of motion is available as supplementary material, comprising three video clips: Bilateral heel-rise (Video 1), single-leg heel-rise on the operated side (Video 2), and ankle range of motion on the operated side (Video 3). The Achilles Tendon Total Rupture Score (ATRS) was 100/100, with maximal scores across all domains including pain, stiffness, muscle strength, and daily activities [8].

Discussion

This case highlights the management challenges of acute Achilles tendon rupture with severely compromised “mop-

end” tissue quality. Despite poor tissue integrity, excellent long-term outcomes were achieved using Krackow repair with circumferential reinforcement and opportunistic biological augmentation, resulting in a 100/100 ATRS score and full return to competitive football at 3 years.

Surgical considerations

The Krackow technique provides strong tendon fixation and is widely accepted in Achilles tendon repair. Biomechanical studies demonstrate high failure loads, especially when combined with augmentation techniques [9]. Alternative techniques such as the Giftbox or triple Kessler methods offer comparable strength profiles, but the Krackow technique remains preferred by many surgeons due to its familiarity and reproducibility [10].

In cases with severely compromised tissue quality, primary repair alone may be insufficient, and additional mechanical reinforcement is often required. Circumferential suture reinforcement offers additional mechanical stability and may reduce early gap formation, particularly in poor-quality tendon tissue [5]. This approach is simple, cost-effective, and applicable in any surgical setting.

Opportunistic biological augmentation

This case proposes the concept of “opportunistic biological augmentation” – where viable local soft tissue is preserved and utilized rather than excised. The rationale for preservation was based on four considerations:

1. Viability: Confirmed by punctate bleeding on gentle manipulation, contrasting sharply with the avascular macerated tendon ends.
2. Biological contribution: Vascularized tissue may contribute to a favorable biological environment that supports tendon healing through mechanisms including cellular activity, neovascularization, collagen deposition, and tissue remodeling.
3. Mechanical support: The augmentation layer may provide an additional protective covering over the repair construct, potentially helping to shield it during the early healing phase.
4. No donor-site morbidity: Tissue already present within the operative field is utilized [4].

The central concept of this report is not the introduction of a new repair technique, but rather a change in intraoperative decision-making: The recognition and preservation of viable local soft tissue that would otherwise be discarded.

This concept aligns with previous descriptions of local tissue augmentation in Achilles reconstruction [11,12], but extends its application to the acute setting using tissue that would conventionally be discarded. Hallock described the “Achilles wraparound flap,” using local soleus muscle to enhance healing [11], and Maffulli and Ajis advocated local muscle flaps in chronic ruptures [12]. This report extends these biological principles to the acute setting.

To the best of our knowledge, no previous publication has formally described the preservation of traumatically displaced viable local tissue as an opportunistic biological augmentation strategy during acute Achilles tendon repair. We therefore propose this as a novel surgical concept warranting further study.

Importantly, the augmentation in this case was not pre-planned. It resulted from an intraoperative judgment when unexpectedly viable local tissue, which would otherwise have been discarded, was encountered during routine exploration of the rupture site. This opportunistic decision represents the essence of the proposed concept: not a new suture technique or a new tissue flap, but a new way of thinking – transforming tissue that would conventionally be discarded into a potentially valuable biological resource without additional planning, dissection, or morbidity.

Unlike conventional augmentation techniques – which require pre-operative planning, tendon harvest, additional dissection, or formal reconstruction procedures – opportunistic biological augmentation is an intraoperative decision based solely on the preservation of traumatically displaced but viable local tissue that would otherwise have been discarded. (Table 2)

This approach requires no additional equipment beyond the standard Achilles tendon repair set, no additional tissue harvest, and no donor-site morbidity. This maneuver did not require appreciable additional operative time or special equipment, as tissue preservation was incorporated into the standard repair steps without a separate operative stage.

Regarding the precise identity of the augmentation tissue: Its macroscopic characteristics – including a mixed pink-red coloration with white fibrous

streaking, punctate bleeding on gentle manipulation, supple musculotendinous consistency, and anatomical location between the repaired tendon and the posterior tibial surface – were collectively consistent with traumatically avulsed viable tissue from the distal gastrosoleus musculotendinous complex – though this could not be confirmed histologically. Importantly, the mixed coloration and texture observed intraoperatively (Fig. 2e and f) preclude definitive identification as purely muscular tissue; the white fibrous component suggests a tendinous or fascial contribution alongside the muscular element. Formal histological confirmation was not performed, as biopsy was not clinically indicated in this acute setting. The tissue is therefore described in descriptive anatomical terms rather than as a definitively identified structure. Regardless of its precise histological identity, its macroscopic viability made it a valuable biological augmentation substrate, and its utilization is justified on functional and biological grounds rather than histological certainty.

Functional outcome

The patient achieved a 100/100 ATRS and full return to competitive sport at 3 years, with outcomes appearing comparable to published return-to-sport data following

Table 2: Comparison of conventional augmentation techniques and opportunistic biological augmentation

Feature	Conventional augmentation	Opportunistic biological augmentation
Pre-operative planning	Required	Not required
Tissue source	Harvested from remote or local donor site	Traumatically displaced local tissue within injury zone
Additional dissection	Required	None
Additional operative time	Significant	None formally recorded; tissue preservation incorporated into standard repair without a separate operative stage
Donor-site morbidity	Present (e.g., plantaris harvest, muscle flap)	None
Decision timing	Pre-operative or planned intraoperative	Opportunistic intraoperative
Equipment required	May require additional instruments	None beyond standard repair set
Histological certainty of tissue	Generally known	Not routinely available; macroscopic viability guides decision-making
Biological rationale	Planned biological augmentation	Utilization of unexpectedly encountered viable tissue within the operative field
Applicability	Selected cases with planned augmentation	Any case where viable displaced tissue is encountered

Achilles tendon repair [13,14]. Surgical management is also associated with lower re-rupture rates compared with non-operative treatment [3,15]. A recent systematic review and meta-analysis reported that 65–100% of patients returned to sport between 3 and 13.4 months post-surgery [13,14], while among professional athletes the mean time to return to competitive play is approximately 11 months with a return rate of 76% [16]. A scoping review of elite athletes confirmed return rates exceeding 70% following surgical repair [17], and a review of return-to-sport outcomes further supports surgery in active patients with high functional demands [18]. The 12-month milestone to first competitive match in this case falls within the published range, and the extended timeline to full pre-injury fitness at 16 months is consistent with a cautious approach appropriate for cases with severely compromised tissue quality.

The post-operative rehabilitation milestones documented up to 13 weeks fall within the accepted range for complex Achilles tendon repairs, reflecting an appropriately cautious approach given the poor intraoperative tissue quality. While more accelerated early mobilization protocols have been described [19], the graduated progression to FWB at 13 weeks is consistent with published protocols for cases with compromised tendon integrity.

It is important to acknowledge that the favorable outcome reported in this case cannot be attributed solely to the biological augmentation. The meticulous primary repair, circumferential suture reinforcement, and structured early rehabilitation each contributed to the overall result. The present report does not seek to establish causality between the augmentation and the outcome. Rather, it demonstrates the technical feasibility of preserving viable local soft tissue and introduces this maneuver as a potentially valuable biological adjunct that warrants prospective investigation.

Limitations

This is a single case report, limiting generalisability. Histological confirmation of the augmented tissue was not performed, as discussed in Section 3.2; the decision was based on macroscopic assessment of viability, and histological analysis would not have altered the surgical plan. Furthermore, the exact time interval between identification of the viable tissue and its incorporation into the repair was not formally recorded, as the decision to preserve and utilize the tissue was made immediately upon encounter during the operative procedure, without a defined waiting period. Post-operative follow-up was documented in the medical record up to 13 weeks. Beyond this point, the patient did not attend scheduled clinic appointments, and all subsequent milestones – including return to jogging, team training, and competitive match play –

were based entirely on patient recall at the 3-year follow-up visit. This represents a limitation in the objectivity of the return-to-sport timeline. Furthermore, the rehabilitation protocol was not formally standardised. Despite these limitations, the robust 3-year functional outcomes – including objective measures such as single-leg heel-rise testing, bilateral calf circumference measurement, and a 100/100 ATRS score – provide meaningful evidence supporting the feasibility and potential value of this approach. Furthermore, because this is a single case report, it is not possible to determine the relative contribution of the circumferential suture reinforcement versus the biological augmentation to the excellent clinical outcome. Because only a single patient is presented, reproducibility of this approach across different rupture patterns and tissue presentations cannot be established. Future prospective comparative studies are required to determine whether opportunistic biological augmentation provides measurable benefits beyond meticulous primary repair alone. Advanced post-operative imaging such as magnetic resonance imaging or ultrasound elastography may also help clarify the structural contribution of preserved augmentation tissue in future studies.

Conclusion

Krackow repair with circumferential suture reinforcement combined with opportunistic preservation of viable local soft tissue was associated with an excellent long-term functional outcome in this patient, with a 100/100 ATRS score and full return to competitive football at 16 months.

This case proposes the concept of opportunistic biological augmentation – a simple, cost-free adjunct that may provide additional biological support for healing in selected cases of poor tendon tissue quality. While further studies are required to establish its broader applicability, this approach may be considered when viable local soft tissue is encountered intraoperatively. The underlying principle may extend to other acute tendon repair settings – such as rotator cuff, patellar tendon, or quadriceps tendon repair – wherever traumatically displaced viable soft tissue is encountered. This concept requires prospective validation in larger patient cohorts before routine clinical adoption can be recommended.

Clinical Message

In acute Achilles tendon repair, surgeons may consider inspecting the rupture site for viable displaced soft tissue before debridement. When such tissue is encountered – identifiable by punctate bleeding on gentle manipulation and macroscopic viability – preservation and utilization as an onlay biological augmentation layer is a simple, cost-free, and low-risk maneuver that may provide additional biological support for healing in cases with poor tendon tissue quality.

Declaration of patient consent: The authors certify that they have obtained all appropriate patient consent forms. In the form, the patient has given the consent for his/ her images and other clinical information to be reported in the journal. The patient understands that his/ her names and initials will not be published and due efforts will be made to conceal their identity, but anonymity cannot be guaranteed.

Conflict of interest: Nil **Source of support:** None

References

1. Lantto I, Heikkinen J, Flinkkilä T, Ohtonen P, Leppilahti J. Epidemiology of Achilles tendon ruptures: Increasing incidence over a 33-year period. *Scand J Med Sci Sports* 2015;25:e133-8.
2. Khan RJ, Fick D, Keogh A, Crawford J, Brammar T, Parker M. Treatment of acute Achilles tendon ruptures. A meta-analysis of randomized, controlled trials. *J Bone Joint Surg Am* 2005;87:2202-10.
3. Fan L, Hu Y, Zhou L, Fu W. Surgical vs. nonoperative treatment for acute Achilles' tendon rupture: a meta-analysis of randomized controlled trials. *Front Surg* 2024;11:1483584.
4. Akgün U, Erol B, Karahan M. Primary surgical repair with the Krackow technique combined with plantaris tendon augmentation in the treatment of acute Achilles tendon ruptures. *Acta Orthop Traumatol Turc* 2006;40:228-33.
5. Zhang YJ, Zhang C, Wang Q, Lin XJ. Augmented versus nonaugmented repair of acute Achilles tendon rupture: a systematic review and meta-analysis. *Am J Sports Med* 2018;46(7):1767-1772.
6. Prejbeanu R, Vermesan D, Balanescu A, Mioc ML, Haragus H. Repair of acute Achilles tears with plantaris augmentation. *Int Orthop* 2021;45:2885-90.
7. Thompson TC, Doherty JH. Spontaneous rupture of tendon of Achilles: A new clinical diagnostic test. *J Trauma* 1962;2:126-9.
8. Nilsson-Helander K, Thomée R, Silbernagel KG, Thomée P, Faxén E, Eriksson BI, et al. The Achilles tendon total rupture score (ATRS): Development and validation. *Am J Sports Med* 2007;35:421-6.
9. Diniz P, Pacheco J, Fernandes RM, Pereira H, Castelo Ferreira F, Kerkhoffs GMMJ. Modified triple Kessler with least risk of elongation among Achilles tendon repair techniques: a systematic review and network meta-analysis of human cadaveric studies. *Knee Surg Sports Traumatol Arthrosc* 2023;31(5):1644-1657.
10. Clanton TO, Haytmanek CT, Williams BT, Civitarese DM, Turnbull TL, Massey MB, et al. A biomechanical comparison of an open repair and 3 minimally invasive percutaneous Achilles tendon repair techniques during a simulated, progressive rehabilitation protocol. *Am J Sports Med* 2015;43:2179-86.
11. Hallock GG. Multiple, synchronous ipsilateral soleus muscle flaps, including the Achilles "wraparound" flap. *Ann Plast Surg* 1998;41(1):46-51.
12. Maffulli N, Ajis A. Management of chronic ruptures of the Achilles tendon. *J Bone Joint Surg Am* 2008;90:1348-60.
13. Bak BM, Seow D, Teo YZE, Hasan MY, Pearce CJ. Return to play and functional outcomes following treatment of acute Achilles tendon ruptures: A systematic review and meta-analysis. *J Foot Ankle Surg* 2024;63:420-9.
14. Zellers JA, Carmont MR, Grävare Silbernagel K. Return to play post-Achilles tendon rupture: A systematic review and meta-analysis of rate and measures of return to play. *Br J Sports Med* 2016;50:1325-32.
15. Ochen Y, Beks RB, Van Heijl M, Hietbrink F, Leenen LP, Van Der Velde D, et al. Operative treatment versus nonoperative treatment of Achilles tendon ruptures: Systematic review and meta-analysis. *BMJ* 2019;364:k5120.
16. Johns W, Walley KC, Seedat R, Thordarson DB, Jackson B, Gonzalez T. Career outlook and performance of professional athletes after Achilles tendon rupture: a systematic review. *Foot Ankle Int* 2021;42(4):495-509.
17. LaPrade CM, Chona DV, Cinque ME, Freehill MT, McAdams TR, Abrams GD, et al. Return-to-play and performance after operative treatment of Achilles tendon rupture in elite male athletes: A scoping review. *Br J Sports Med* 2022;56:515-20.
18. Vaidya SR, Sharma SC, Al-Jabri T, Kayani B. Return to sport after surgical repair of the Achilles tendon. *Br J Hosp Med* 2023;84:1-14.
- McCormack R, Bovard J. Early functional rehabilitation or cast immobilisation for the postoperative management of acute Achilles tendon rupture? A systematic review and meta-analysis of randomised controlled trials. *Br J Sports Med* 2015;49:1329-35.

Acknowledgement: The author wishes to express sincere gratitude to Dr. Fath Allah Fathy Awad, MD, Radiology Consultant, Radiology Department, Khafji General Hospital, for his expertise and cooperation in performing and reporting the pre- and postoperative ultrasound studies that contributed to this case report.

Conflict of Interest: Nil
Source of Support: Nil

Consent: The authors confirm that informed consent was obtained from the patient for publication of this article

How to Cite this Article

Albeshlawy AA. Opportunistic Biological Augmentation during Acute Achilles Tendon Repair: A Novel Surgical Concept With Three-Year Follow-Up – A Case Report. *Journal of Orthopaedic Case Reports* 2026 September;16(09):367-373.

